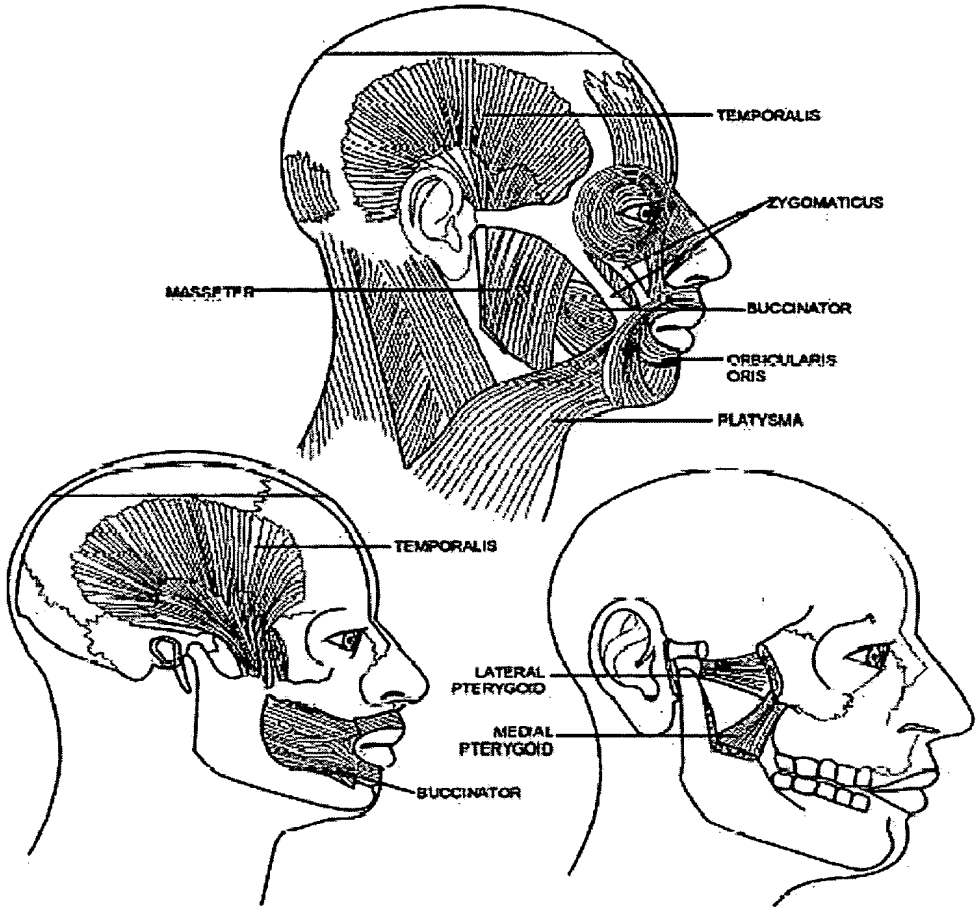
TEMPORALIS
ZYGOMATICUS
MASSETER
BUCCINATOR
ORBICULARIS ORIS
PLATYSMA
TEMPORALIS
LATERAL PTERYGOID
MEDIAL PTERYGOID
BUCCINATOR

Figure 1